

# Vessel Density Changes on Optical Coherence Tomography Angiography after Vascular Endothelial Growth Factor Inhibitor Treatment for Diabetic Macular Edema

# 🛛 Kai Xiong Cheong, 🕲 Shu Yen Lee, 🕲 Marcus Ang, 🕲 Kelvin Yi Chong Teo

Singapore Eye Research Institute, Singapore National Eye Centre, Singapore

## Abstract

**Objectives:** To evaluate the changes in macular vessel density after treatment with vascular endothelial growth factor (VEGF) inhibitors in center-involving diabetic macular edema (DME) and to compare these changes between anatomical responders and non-responders. **Materials and Methods:** This retrospective study included 22 eyes with center-involving DME. All eyes had 3 consecutive administrations of VEGF inhibitors. Optical coherence tomography (OCT) and OCT angiography (OCTA) of the macula with manual adjustment of segmentation lines were performed at baseline and after treatment. Vessel density in the central and parafoveal regions of the superficial and deep capillary plexus (SCP/DCP) were measured at baseline and after treatment. Vessel density and changes therein were compared between anatomical responders and non-responders as defined by changes in central subfield thickness (CST).

**Results:** Overall, there were no significant differences in vessel density in the central and parafoveal regions of the SCP and DCP after treatment compared to baseline. After categorization by anatomical response, 12 eyes were responders (CST decreased by  $173.7\pm47.7$  µm) and 10 eyes were non-responders (CST increased by  $20.8\pm38.9$  µm) (p<0.0001). There were no corresponding significant differences between responders and non-responders in SCP and DCP vessel density or changes therein after treatment.

**Conclusion:** There were no significant changes in macular vessel density after the early stages of VEGF inhibitor treatment for DME, and there was no relationship with the anatomical response. The effect of VEGF inhibitors in DME treatment may not be related to increasing vessel density.

**Keywords:** Optical coherence tomography angiography, vessel density, superficial capillary plexus, deep capillary plexus, vascular endothelial growth factor inhibitor, treatment response

# Introduction

Diabetic macular edema (DME) is a major cause of visual impairment in patients with diabetes mellitus and it occurs as a result of the breakdown of the blood retinal barrier due to metabolic changes associated with hyperglycemia.<sup>1</sup> The current

treatment for DME targets vascular endothelial growth factor (VEGF), which has been identified as the most important factor in the pathogenesis of DME.<sup>2</sup> However, while there is often a functional improvement after the resolution of DME with VEGF inhibition, ischemic changes may still result in irreversible vision loss in the absence of edema.

Address for Correspondence: Kelvin Yi Chong Teo, Singapore Eye Research Institute, Singapore National Eye Centre, Singapore E-mail: kelvin.teo.y.c@singhealth.com.sg ORCID-ID: orcid.org/0000-0002-7458-7081 Received: 14.03.2020 Accepted: 18.05.2020

Cite this article as: Cite this article as: Cheong KX, Lee SY, Ang M, Teo KYC. Vessel Density Changes on Optical Coherence Tomography Angiography after Vascular Endothelial Growth Factor Inhibitor Treatment for Diabetic Macular Edema. Turk J Ophthalmol. 2020;50:343-350

> <sup>©</sup>Copyright 2020 by Turkish Ophthalmological Association Turkish Journal of Ophthalmology, published by Galenos Publishing House.

Assessment of the perfusion status of the macula, which is an important prognostic factor in DME, requires fundus fluorescein angiography (FA).<sup>3,4</sup> FA requires the administration of fluorescein dye. FA is invasive and relatively more time consuming compared with optical coherence tomography angiography (OCTA).<sup>3,4</sup> OCTA is a relatively new, non-invasive and rapid method of producing high-resolution and depth-resolved images of the retinal vasculature without the intravenous administration of dye.<sup>5,6,7,8,9,10</sup> Layer-by-layer imaging can be performed on OCTA to assess the superficial and deep capillary plexuses (SCP/DCP) separately. En face images showing vascular changes on OCTA can be correlated with corresponding structural changes on OCTA B-scans.<sup>5,6,7,8,9,10</sup> OCTA is also easier to perform on sequential visits compared with conventional FA.<sup>5,6,7,8,9,10</sup>

In the assessment of diabetic retinopathy (DR) and DME, OCTA attempts to provide various quantitative parameters including vessel density and foveal avascular zone (FAZ) area.<sup>11,</sup> 12,13,14,15,16,17,18,19,20,21,22,23,24,25,26,27 Of interest in this study is vessel density on OCTA, which is a quantification of the number of vessels in a region of interest.23 Many studies have reported decreased vessel density in the SCP and DCP in eyes with DR and DME compared with normal controls.<sup>11,12,13,14,16,17,19,21,22</sup> This decrease is also more consistent in the DCP than the SCP.<sup>13,16,20</sup> Notably, the changes in these OCTA parameters have been reported in diabetic patients without clinical signs of DR, which suggests a potential role of OCTA parameters in demonstrating early microvascular alterations in the capillary plexuses.<sup>28,29</sup> In a recent prospective study, vessel density of the SCP and DCP were reported to predict the progression of DME and DR, respectively.21

However, the effect of VEGF inhibitor on macular vessel density in DME treatment remains controversial. While some studies reported an increase in vessel density after VEGF inhibitor treatment,<sup>20,22</sup> others reported no change in vessel density in both the DCP and SCP despite reductions in edema and retinal thickness after treatment.<sup>17,18,19,25</sup> It was also reported that certain eyes may not respond to VEGF inhibitors and demonstrate lower vessel density in the DCP but not the SCP.<sup>16,20</sup> Damage to the DCP could thus be a useful predictor of response to VEGF inhibitor treatment in DME.16,20 Identification of factors associated with response and non-response to VEGF inhibitors is important because non-responders often require more treatments, which in turn increases cost and poses a significant burden on patients.<sup>30</sup> In addition, delayed resolution of macular edema may cause photoreceptor damage that is irreversible.31

The equivocal findings in prior studies have resulted in the lack of widespread clinical use of OCTA in assessing DME. These inconsistencies can be attributed to the inherent shortcomings of OCTA. These include inaccurate segmentation and difficulty in obtaining vascular quantification as a result of distorted anatomy in diseased states.<sup>32</sup> Furthermore, there is no consensus regarding the interpretation of DME features such as cysts and non-perfusion areas on OCTA.<sup>26</sup> This study aimed to evaluate changes in macular vessel density in the central and parafoveal regions at the level of the SCP and DCP after 3 consecutive intravitreal VEGF inhibitor treatments in patients with treatment-naïve DME by comparing pre- and posttreatment OCTA images. Meticulous manual adjustment of the segmentation lines in each OCTA scan was performed when necessary to ensure accuracy and to allow quantification of the macular vessel density with the in-built software. Macular vessel density in the SCP and DCP and changes therein were subsequently compared between anatomical responders and non-responders.

## Materials and Methods

We performed a retrospective comparative study. All subjects had treatment-naïve center-involving DME diagnosed by a trained retina specialist with fundus slit-lamp biomicroscopy and OCT. All eyes had 3 consecutive administrations of VEGF inhibitors at least 30 days apart. A trained retinal specialist reviewed all the participants.

The inclusion criteria were treatment-naïve center-involving DME eyes with a central subfield thickness (CST) of 250 µm or greater,<sup>33</sup> no previous documented DME, and adequate media clarity to obtain OCT and OCTA images. Exclusion criteria were significant ocular media opacity affecting the quality of the ophthalmic imaging, clinical evidence of retinal disease apart from DR, previous retinal surgery, and previous DME treatment.

Response was defined anatomically as a 10% decrease in CST from baseline.<sup>33</sup> The DRCR Network has established that a change in OCT thickness of 10% or more is indicative of a real change in thickness that can be considered in the decision to continue or initiate treatment.<sup>34</sup> Spectral-domain OCT and OCTA were performed at baseline and after the 3 VEGF inhibitor treatments. The study was conducted at the Singapore National Eye Centre, Singapore Health Services, Singapore. The study was approved by the Institutional Review Board and conformed to the tenets of the Declaration of Helsinki.

#### Optical Coherence Tomography Angiography

The Triton (Topcon DRI OCT Triton Swept Source OCT; Topcon, Tokyo, Japan) features a wavelength of 1050 nm, an A-scan rate of 100000 A-scans per second, and an axial and transversal resolution of 8 and 20  $\mu$ m in tissue, respectively. The scanning area was captured in 3x3 mm sections centered on the fovea. An active eye tracker was employed to reduce motion and blinking artifacts during OCTA.

The OCTA images were obtained with a minimum signal strength index of 50 and above and a quality score of 40 and above. The OCTA images were also assessed to look for blurriness, localized weak signals or signal loss, irregular vessel patterns and disc boundaries due to motion artifacts, and off-centered scans. The OCTA images were processed by the OCT Angiography Ratio Analysis (OCTARA) detection software.

#### **OCTA** Segmentation

Automatic segmentation lines were used to divide the retinal capillary plexus into the SCP and DCP layers. The SCP was

defined as the region between the vitreoretinal interface and the outer border of the ganglion cell layer. It was segmented with one boundary at 2.6  $\mu$ m below the internal limiting membrane and the other 15.6  $\mu$ m below the inner plexiform layer (IPL). The DCP, defined as the region between the inner border of the IPL and the outer border of the outer plexiform layer, was automatically segmented with the boundaries set at 15.6  $\mu$ m and 70.2  $\mu$ m beneath the IPL, respectively.

The accuracy of the automatic segmentation lines was verified visually and independently by experienced graders (K.Y.C.T. and K.X.C.) by examining each B-scan image. Visual verification was necessary because large intraretinal cysts in DME often spanned multiple layers and this frequently caused segmentation errors, especially in the IPL, which is the layer that differentiates the SCP and DCP. Inaccurate segmentation was defined if the border between the SCP and DCP was not located within the range of the IPL. Segmentation errors were manually corrected by both graders using the built-in OCTARA software and vessel density was recalculated based on the new segmentation boundaries. Segmentation was deemed satisfactory when both graders agreed that the lines correlated to the correct anatomical layer.

The segmentation boundaries for all eyes in the SCP and DCP were assessed and manually corrected on two separate occasions by the same experienced grader (K.Y.C.T.). The resultant measurements were compared to calculate the intraclass correlation coefficient (ICC) as an assessment of the inter-session repeatability of the measurements for all sectors in the SCP and DCP.

## Vessel Density Measurement

The vessel density values were obtained from a 3-mm circular Early Treatment DR Study (ETDRS) grid centered over the fovea. Vessel density was calculated as the proportion of the measured area occupied by blood vessels at the level of the SCP and DCP. The grid displayed the vessel density of each of the sectors. The central region was defined as the central 1-mm sector of the ETDRS grid. The parafoveal region was defined as the intervening region from the central 1-mm sector to the 3-mm boundary of the ETDRS grid. The vessel density of the central, parafoveal regions, and entire 3-mm region at the levels of SCP and DCP were obtained. Figure 1 is a schematic diagram that indicates the relative locations of the central and parafoveal regions.

#### Optical Coherence Tomography of the Macula

To assess CST, the Spectralis OCT (Heidelberg Engineering, Heidelberg, Germany) was used. A 25-line horizontal raster scan  $(20^{\circ}x20^{\circ}, 6.0x6.0 \text{ mm})$  centered on the fovea was performed, with 9 frames averaged in each OCT B-scan. The CST was read off from the central 1-mm sector of the ETDRS grid centered over the fovea.

# Statistical Analysis

Statistical analysis was performed using the Statistical Package for the Social Sciences (IBM SPSS Statistics for Windows, Version 21.0; IBM Corp, Armonk, New York). Continuous variables were expressed as the mean ± standard deviation. Comparisons between groups were evaluated using the paired samples t test, chi-square test, or Fisher exact test where appropriate. A p value <0.05 was considered statistically significant.

# Results

A total of 22 eyes of 22 patients (10 males and 12 females) were studied. The average age was  $53.6\pm8.0$  years. At the point of diagnosis, all 22 eyes had center-involving DME with DR at different clinical stages (13 eyes had mild non-proliferative DR, 4 eyes had moderate non-proliferative DR, 5 eyes had severe non-proliferative DR). The mean follow-up time was  $96.0\pm8.0$  days. As treatment, 20 eyes received monthly intravitreal bevacizumab and 2 eyes received monthly intravitreal aflibercept.

Table 1 shows the CST and vessel density for the entire study population at baseline and after treatment. Overall, there were no significant differences in SCP or DCP vessel density in the central and parafoveal regions after treatment compared to baseline, while CST decreased from 416.5  $\mu$ m to 331.2  $\mu$ m (p=0.025).

The eyes were subsequently categorized according to anatomical response: 12 eyes were considered responders and 10 eyes were considered as non-responders. There were no significant differences in the age ( $54.2\pm7.6$  vs  $52.8\pm8.9$  years, p=0.695), gender (7 vs 6 females, p=0.938), and follow-up time ( $97.6\pm7.8$  vs  $94.1\pm8.3$  days, p=0.321) between the responders and non-responders. CST and vessel density of the SCP and DCP also did not differ significantly between the responders and non-responders at baseline (p>0.05).

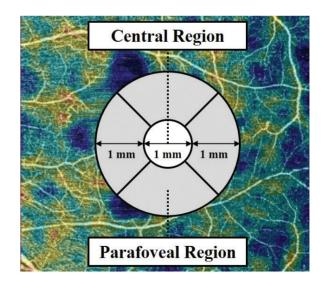

**Figure 1.** Schematic diagram of the 3 mm ETDRS grid centered over the fovea. The central 1-mm sector (shown in white) is the central region. The parafoveal region is the area (shown in gray) between the central 1-mm sector and the boundary of the 3-mm grid. The vessel density of the parafoveal region is the mean of the vessel density of the 4 sectors surrounding the central region. The average vessel density of the SCP and DCP were calculated as the mean of the vessel density of the entire grid

ETDRS: Early treatment of diabetic retinopathy study, SCP: Superficial capillary plexus , DCP: Deep capillary plexus

After treatment, CST decreased by 173.7  $\mu$ m in responders and increased by 20.8  $\mu$ m in non-responders (p<0.0001). There were no corresponding significant differences in vessel density or changes therein between the responders and non-responders in the SCP and DCP after treatment. Table 2 shows the CST and vessel density of the responders and non-responders at baseline and after treatment.

Figure 2 shows serial multimodal images of a responder and non-responder. These images demonstrate the lack of corresponding change in vessel density in the SCP and DCP regardless of the anatomical response in the retina after VEGF inhibitor treatment.

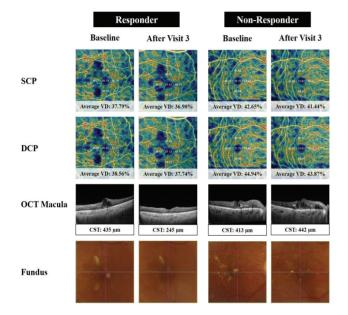

Figure 2. Serial multimodal images of a responder and non-responder. The vessel density (VD) of the superficial capillary plexus (SCP) and deep capillary plexus (DCP), optical coherence tomography (OCT) images of the macula, and fundus photographs at baseline and after the third visit are shown. Responder: Though the responder demonstrated anatomical improvement with a decrease in central subfield thickness, intraretinal fluid, subretinal fluid, and cystic spaces, there was no significant corresponder demonstrated anatomical worsening. Similarly, there was also no significant corresponding change in the vessel density in the SCP and DCP and DCP

The automatic segmentation lines, particularly over the areas affected by DME, had to be readjusted for all eyes in this study. Inter-session repeatability of the measurements was good for all sectors in the SCP and DCP (ICC =0.96 and 0.85, respectively).

#### Discussion

In this pilot observational study which involved detailed manual segmentations of OCTA scans to evaluate macular vessel density in DME, the macular vessel density of the SCP and DCP were evaluated after 3 consecutive treatments of VEGF inhibitors. The vessel density and its changes were subsequently compared between anatomical responders and non-responders as defined by the CST change. We demonstrated that there were no significant changes in macular vessel density after VEGF inhibitor treatment and no relationship between macular vessel density and CST.

The previous studies describing longitudinal changes in vessel density after treatment reported conflicting results.<sup>16,17,18,19,20,21,22</sup> Three studies demonstrated no significant differences in vessel density measured on OCTA after intravitreal injections despite improvement in edema and CST.<sup>17,19,25</sup> These findings are similar to those of the current study. Several reasons have been postulated to explain this. Firstly, the retinal vessels which sustain ischemic damage in DME may not recover and perfuse after VEGF inhibition.<sup>17</sup> Secondly, the displacement of the vessel plexus secondary to cystoid spaces in DME may only displace the retinal vessels without causing additional loss, hence the unchanged vessel density after resolution of the fluid and cystic spaces following treatment.<sup>15</sup> The absence of significant change can also be attributed to the limitation and inaccuracy of automatic segmentation in OCTA as a result of anatomical distortion of the retinal layers in DME.17,18,19

Our findings were not confounded by segmentation inaccuracies because of our meticulous manual adjustment of the segmentation lines with the resultant good inter-session repeatability. The decrease in CST among responders supports previous findings that VEGF inhibitors reduce macular leakage by targeting VEGF and decreasing vessel hyperpermeability.<sup>2</sup> However, the lack of corresponding change in the vessel density in the SCP and DCP regardless of the anatomical response of the

Table 1. Central subfield thickness (CST) and vessel density in the study population at baseline and after treatment				
	Baseline n=22	After treatment n=22	р	
	Mean (SD)	Mean (SD)		
CST (µm)	416.5 (73.9)	331.2 (91.4)	0.025	
SCP central vessel density (%)	19.9 (2.7)	20.4 (2.7)	0.670	
SCP parafoveal vessel density (%)	45.8 (4.3)	45.8 (3.9)	0.999	
SCP average vessel density (%)	40.6 (4.2)	40.7 (3.8)	0.954	
DCP central vessel density (%)	20.9 (2.9)	21.4 (2.9)	0.692	
DCP parafoveal vessel density (%)	45.9 (4.6)	45.8 (4.3)	0.959	
DCP average vessel density (%)	40.9 (4.3)	41.0 (4.1)	0.956	
n: number, SD: Standard deviation, SCP: Superficial capillary plexi	us, DCP: Deep capillary plexus	·		

retina after VEGF inhibitor treatment indicates that the effect of VEGF inhibitors in DME treatment may not be related to increasing vessel density. Any improvement of macular ischemia, therefore, may be an indirect effect of improved tissue perfusion and nutrition and not necessarily due to significant changes in the retinal vasculature.<sup>25</sup>

In contrast, other studies have reported a relationship between macular vessel density and response to DME treatment. A study reported that vessel density in the DCP, but not the SCP, was significantly increased after 12 months subsequent to the initial resolution of DME.<sup>20</sup> There was also a study which reported that vessel density in the central region decreased by 8% after 3 aflibercept injections but remained unchanged in the parafoveal region.<sup>24</sup> It was also reported that certain eyes may not respond to VEGF inhibitors and demonstrate a lower vessel density in the DCP but not the SCP.<sup>16,20</sup> Another study reported that the vessel density of the SCP and DCP in the inner and outer parafovea increased significantly after 3 ranibizumab injections, but did not return to the normal levels.<sup>22</sup>

In comparison, we demonstrated that there were no significant changes in the macular vessel density of the SCP and DCP after the VEGF inhibitor treatment and there was no relationship between macular vessel density and CST. The inconsistency in findings among different studies can be attributed to differences in study populations, baseline characteristics, treatment, followup time, and imaging modalities used. See Table 3 for a comparison among studies. Of note, the criterion for response to VEGF inhibitor treatment used is also different. Two studies defined response by a reduction of more than 50 µm in CST after 3 consecutive anti-VEGF treatments.<sup>16,20</sup> Therefore, responders which were defined as such might have been a subgroup with a very robust response to VEGF inhibitor treatment.<sup>25</sup> In contrast, we defined response anatomically as a 10% decrease in CST from baseline.<sup>33,34</sup>

The mechanisms supporting an association between the improvement in the DCP and treatment response are also not clearly defined.<sup>16,20</sup> A suggestion is that retinal fluid production originates from the SCP and is absorbed through Müller cells and the DCP in normal eyes.<sup>35</sup> Hence, a recovery in the DCP could theoretically help resolve the edema in DME. Another possible explanation is that an improvement in the DCP will decrease the drive for VEGF production and aid the response to VEGF inhibitors.<sup>16,20</sup>

Separately, the observations in this study also agree with previous studies that demonstrated that VEGF inhibitors do not worsen retinal capillary nonperfusion.<sup>36</sup> The link between

	Responder n=12	Non-responder n=10	р
	Mean (SD)	Mean (SD)	
Baseline	·		
CST (µm)	436.3 (78.9)	392.7 (63.2)	0.174
SCP central vessel density (%)	19.8 (2.5)	20.1 (3.1)	0.804
SCP parafoveal vessel density (%)	45.7 (4.6)	46.0 (4.1)	0.875
SCP average vessel density (%)	40.5 (4.5)	40.8 (4.1)	0.873
DCP central vessel density (%)	20.2 (3.0)	21.7 (2.7)	0.236
DCP parafoveal vessel density (%)	46.5 (4.5)	45.2 (4.8)	0.520
DCP average vessel density (%)	41.2 (4.3)	40.5 (4.6)	0.716
After treatment			
CST (µm)	262.6 (56.9)	413.5 (41.8)	< 0.0001
SCP central vessel density (%)	20.5 (2.6)	20.2 (2.9)	0.801
SCP parafoveal vessel density (%)	45.3 (3.9)	46.5 (4.1)	0.491
SCP average vessel density (%)	40.3 (3.9)	41.2 (3.8)	0.592
DCP central vessel density (%)	21.1 (3.0)	21.8 (2.8)	0.581
DCP parafoveal vessel density (%)	46.6 (4.3)	44.9 (4.4)	0.372
DCP average vessel density (%)	41.5 (4.2)	40.3 (4.1)	0.508
Change			
Change in CST (µm)	-173.7 (47.7)	20.8 (38.9)	< 0.0001
Change in SCP average vessel density (%)	-0.2 (2.7)	0.4 (2.5)	0.598
Change in DCP average vessel density (%)	0.3 (2.7)	-0.2 (2.8)	0.675
n: number, SD: Standard deviation, SCP: Superficial capillary plexus, DCP: Dec	ep capillary plexus		

Table 3. Comparison of studies						
Study	Intravitreal treatment	Number of injections	OCTA device	Outcome		
Ghasemi Falavarjani et al. <sup>19</sup>	Bevacizumab, ranibizumab, or aflibercept	1	Angiovue/RTVue XR Avanti OCT	No significant change in SCP or DCP vessel density		
Toto et al. <sup>17</sup>	Dexamethasone implant	1	Angiovue/RTVue XR Avanti OCT	No significant change in SCP or DCP vessel density		
Moon et al. <sup>20</sup>	Bevacizumab, ranibizumab, aflibercept, with/without dexamethasone implant	Variable, depending on response	Angiovue/RTVue XR Avanti OCT	Increase in vessel density in DCP but not in SCP		
Hsieh et al. <sup>22</sup>	Ranibizumab	3	Angiovue/RTVue XR Avanti OCT	Increase in SCP and DCP vessel density, but not to normal levels		
Dastiridou et al. <sup>24</sup>	Aflibercept	3	DRI OCT Triton Plus	Decrease in vessel density in the central region, but no significant change in the parafovea		
Sorour et al. <sup>25</sup>	Bevacizumab, ranibizumab, or aflibercept	3	Angiovue/RTVue XR Avanti OCT	No significant change in SCP or DCP vessel density		
OCTA: Optical coheren	ce tomography angiography, SCP: Superficia	ll capillary plexus, DCP: Deep	capillary plexus			

ischemia and the administration of VEGF inhibitors has been investigated with other imaging modalities.<sup>27</sup> Previous case series reported an increased risk of worsening of retinal nonperfusion in eyes with retinal vascular disease following the administration of VEGF inhibitors.<sup>37</sup> These studies attributed the worsening of retinal nonperfusion to the blockage of VEGF, which is a survival factor for vascular endothelial cells.

A strength of this study is the meticulous manual segmentation of the automatic segmentation lines that were erroneous due to the disruption of anatomy in DME. The majority of the automatic segmentation lines, particularly over areas affected by the DME, had to be readjusted for all eyes. This process was performed twice, and the inter-session repeatability of the measurements was good. Another strength is the longitudinal design with the same number of treatments. In addition, the use of the in-built vessel density measurement tool ensured that this technique could be applied in clinical practice without complex image analysis.

#### Study Limitations

There are several limitations in this study. It was retrospective with a small sample size, which may have made it difficult to detect small but significant changes in vessel density. The follow-up period was relatively short, and this may not have allowed for enough time to detect vessel density changes which may have manifested with long-term treatment. This study also included eyes with DR of different severities and treated with different VEGF inhibitors. The capillary response and vessel density changes with each VEGF inhibitor may differ. Averaging the vessel density in the central 3 mm of the ETDRS grid may have resulted in the loss of detection of focal areas of change in vessel density and FA was not performed to confirm the presence of ischemia. Although poor quality images were excluded and the segmentation lines were manually corrected, there is still a possibility of measurement error due to projection artifacts on OCTA that may also have confounded the results. This study was also dependent on manual segmentation of the layers on OCTA to overcome the issues of inaccurate segmentation and difficulty in obtaining vascular quantification as a result of distorted anatomy in diseased states. This was very labor-intensive. However, other methods currently involve custom image processing software that is usually unavailable in clinical settings.

# Conclusion

There were no significant changes in macular vessel density after the early stages of VEGF inhibitor treatment for DME, and there was no relationship with anatomical response. The effect of VEGF inhibitors in DME treatment therefore may not be directly related to increasing vessel density. This is a small pilot study with manual segmentation of each OCTA scan to overcome the issues of inaccurate segmentation and difficulty in obtaining vascular quantification as a result of distorted anatomy in diseased states. Further studies with larger population size and longer duration are needed to exposure the role of OCTA vessel density measurements as a potential biomarker of response to VEGF inhibitor treatment for DME.

## Ethics

Ethics Committee Approval: All procedures performed in studies involving human participants were in accordance with the ethical standards of the institutional and/or national research committee and with the 1964 Declaration of Helsinki and its later amendments or comparable ethical standards.

**Informed Consent:** Informed consent was obtained from all individual participants included in the study.

Peer-review: Externally and internally peer reviewed.

## Authorship Contributions

Surgical and Medical Practices: K.X.C., S.Y.L., M.A., K.YC.T., Consept: K.X.C., S.Y.L., M.A., K.Y.C.T., Design: K.X.C., S.Y.L., M.A., K.Y.C.T., Data Collection or Processing: K.X. C., S.Y.L., M.A., K.Y.C.T., Analysis or Interpretation: K.X.C., S.Y.L., M.A., K.Y.C.T., Literature Search: K.X.C., S.Y.L., M.A., K.Y.C.T., Writing: K.X.C., S.Y.L., M.A., K.Y.C.T.

**Conflict of Interest:** No conflict of interest was declared by the authors.

**Financial Disclosure:** The authors declared that this study received no financial support.

## References

- Yau JW, Rogers SL, Kawasaki R, Lamoureux EL, Kowalski JW, Bek T, Chen SJ, Dekker JM, Fletcher A, Grauslund J, Haffner S, Hamman RF, Ikram MK, Kayama T, Klein BE, Klein R, Krishnaiah S, Mayurasakorn K, O'Hare JP, Orchard TJ, Porta M, Rema M, Roy MS, Sharma T, Shaw J, Taylor H, Tielsch JM, Varma R, Wang JJ, Wang N, West S, Xu L, Yasuda M, Zhang X, Mitchell P, Wong TY, Meta-Analysis for Eye Disease (META-EYE) Study Group. Global prevalence and major risk factors of diabetic retinopathy. Global prevalence and major risk factors of diabetic retinopathy. Diabetes Care. 2012;35:556-564.
- Das A, McGuire PG, Rangasamy S. Diabetic macular edema: pathophysiology and novel therapeutic targets. Ophthalmology. 2015;122:1375-1394.
- Virgili G, Menchini F, Murro V, Peluso E, Rosa F, Casazza G. Optical coherence tomography (OCT) for detection of macular oedema in patients with diabetic retinopathy. Cochrane Database Syst Rev. 2011;CD008081.
- Al-Sheikh M, Akil H, Pfau M, Sadda SR. Swept-source OCT angiography imaging of the foveal avascular zone and macular capillary network density in diabetic retinopathy. Invest Ophthalmol Vis Sci. 2016;57:3907-3913.
- Shahlaee A, Pefkianaki M, Hsu J, Ho AC. Measurement of foveal avascular zone dimensions and its reliability in healthy eyes using optical coherence tomography angiography. Am J Ophthalmol. 2016;161:50-55.e1.
- Kim AY, Chu Z, Shahidzadeh A, Wang RK, Puliafito CA, Kashani AH. Quantifying microvascular density and morphology in diabetic retinopathy using spectral-domain optical coherence tomography angiography. Invest Ophthalmol Vis Sci. 2016;57:OCT362-OCT370.
- Samara WA, Say EA, Khoo CT, Higgins TP, Magrath G, Ferenczy S, Shields CL. Correlation of foveal avascular zone size with foveal morphology in normal eyes using optical coherence tomography angiography. Retina. 2015;35:2188-2195.
- Spaide RF, Klancnik JM, Cooney MJ. Retinal vascular layers imaged by fluorescein angiography and optical coherence tomography angiography. JAMA Ophthalmol. 2015;33:45-50.
- Savastano MC, Lumbroso B, Rispoli M. In vivo characterization of retinal vascularization morphology using optical coherence tomography angiography. Retina. 2015;35:2196-2203.
- Ang M, Tan ACS, Cheung CMG, Keane PA, Dolz-Marco R, Sng CCA, Schmetterer L. Optical coherence tomography angiography: a review of current and future clinical applications. Graefes Arch Clin Exp Ophthalmol. 2018;256:237-245.
- Khadamy J, Abri Aghdam K, Falavarjani KG. An update on optical coherence tomography angiography in diabetic retinopathy. J Ophthalmic Vis Res. 2018;13:487-497.
- Ting DSW, Tan GSW, Agrawal R, Yanagi Y, Sie NM, Wong CW, San Yeo IY, Lee SY, Cheung CMG, Wong TY. Optical Coherence Tomographic Angiography in Type 2 Diabetes and Diabetic Retinopathy. JAMA Ophthalmol. 2017;135:306-312.
- Carnevali A, Sacconi R, Corbelli E, Tomasso L, Querques L, Zerbini G, Scorcia V, Bandello F, Querques G. Optical coherence tomography angiography analysis of retinal vascular plexuses and choriocapillaris in patients with type 1 diabetes without diabetic retinopathy. Acta Diabetol. 2017;54:695-702.
- Hwang TS, Gao SS, Liu L, Lauer AK, Bailey ST, Flaxel CJ, Wilson DJ, Huang D, Jia Y. Automated Quantification of Capillary Nonperfusion Using Optical Coherence Tomography Angiography in Diabetic Retinopathy. JAMA Ophthalmol. 2016;134:367-373.

- Tarassoly K, Miraftabi A, Soltan Sanjari M, Parvaresh MM. The relationship between foveal avascular zone area, vessel density, and cystoid changes in diabetic retinopathy: an optical coherence tomography angiography study. Retina. 2018;38:1613-1619.
- Lee J, Moon BG, Cho AR, Yoon YH. Optical coherence tomography angiography of DME and its association with anti-VEGF treatment response. Ophthalmology. 2016;123:2368-2375.
- Toto L, D'Aloisio R, Di Nicola M, Di Martino G, Di Staso S, Ciancaglini M, Tognetto D, Mastropasqua L. Qualitative and quantitative assessment of vascular changes in diabetic macular edema after dexamethasone implant using optical coherence tomography angiography. Int J Mol Sci. 2017;18:1181.
- Michalska-Małecka K, Knudsen AH. Optical coherence tomography angiography in patients with diabetic retinopathy treated with anti-VEGF intravitreal injections. Medicine (Baltimore). 2017;96:e8379.
- Ghasemi Falavarjani K, Iafe NA, Hubschman JP, Tsui I, Sadda SR, Sarraf D. Optical coherence tomography angiography analysis of the foveal avascular zone and macular vessel density after anti-VEGF therapy in eyes with diabetic macular edema and retinal vein occlusion. Invest Ophthalmol Vis Sci. 2017;58:30-34.
- Moon BG, Um T, Lee J, Yoon YH. Correlation between deep capillary plexus perfusion and long-term photoreceptor recovery after diabetic macular edema treatment. Ophthalmol Retina. 2018;2:235-243.
- Sun Z, Tang F, Wong R, Lok J, Szeto SKH, Chan JCK, Chan CKM, Tham CC, Ng DS, Cheung CY. OCT angiography metrics predict progression of diabetic retinopathy and development of diabetic macular edema: a prospective study. Ophthalmology. 2019;126:1675-1684.
- Hsieh YT, Alam MN, Le D, Hsiao CC, Yang CH, Chao DL, Yao X. OCT angiography biomarkers for predicting visual outcomes after ranibizumab treatment for diabetic macular edema. Ophthalmol Retina. 2019;3:826-834.
- Battista M, Borrelli E, Sacconi R, Bandello F, Querques G. Optical coherence tomography angiography in diabetes: A review. Eur J Ophthalmol. 2020;30:411-416.
- Dastiridou A, Karathanou K, Riga P, Anagnostopoulou S, Balasubramanian S, Mataftsi A, Brazitikos P, Ziakas N, Androudi S. OCT Angiography Study of the Macula in Patients with Diabetic Macular Edema Treated with Intravitreal Aflibercept. Ocul Immunol Inflamm. 2020:1-6.
- 25. Sorour OA, Sabrosa AS, Yasin Alibhai A, Arya M, Ishibazawa A, Witkin AJ, Baumal CR, Duker JS, Waheed NK. Optical coherence tomography angiography analysis of macular vessel density before and after anti-VEGF therapy in eyes with diabetic retinopathy. Int Ophthalmol. 2019;39:2361-2371.
- 26. Parravano M, Costanzo E, Borrelli E, Sacconi R, Virgili G, Sadda SR, Scarinci F, Varano M, Bandello F, Querques G. Appearance of cysts and capillary non perfusion areas in diabetic macular edema using two different OCTA devices. Sci Rep. 2020;10:800.
- Toto L, Evangelista F, Viggiano P, Erroi E, D'Onofrio G, Libertini D, Porreca A, D'Aloisio R, Mariacristina P, Di Antonio L, Di Nicola M, Mastropasqua R. Changes in Ocular Blood Flow after Ranibizumab Intravitreal Injection for Diabetic Macular Edema Measured Using Laser Speckle Flowgraphy. Biomed Res Int. 2020;2020:9496242.
- de Carlo TE, Chin AT, Bonini Filho MA, Adhi M, Branchini L, Salz DA, Baumal CR, Crawford C, Reichel E, Wirkin AJ, Duker JS, Waheed NK. Detection of microvascular changes in eyes of patients with diabetes but not clinical diabetic retinopathy using optical coherence tomography angiography. Retina. 2015;35:2364-2370.
- Dimitrova G, Chihara E, Takahashi H, Amano H, Okazaki K. Quantitative retinal optical coherence tomography angiography in patients with diabetes without diabetic retinopathy. Invest Ophthalmol Vis Sci. 2017;58:190-196.
- Gonder JR, Walker VM, Barbeau M, Zaour N, Zachau BH, Hartje JR, Li R. Costs and quality of life in diabetic macular edema: canadian burden of diabetic macular edema observational study (C-REALITY). J Ophthalmol. 2014;2014:939315.
- Hussain RM, Ciulla TA. Treatment strategies for refractory diabetic macular edema: switching anti-VEGF treatments, adopting corticosteroid-based treatments, and combination therapy. Expert Opin Biol Ther. 2016;16:365-374.

- Onishi AC, Fawzi AA. An overview of optical coherence tomography angiography and the posterior pole. Ther Adv Ophthalmol. 2019;11:2515841419840249.
- 33. Diabetic Retinopathy Clinical Research Network Writing Committee, Bressler SB, Edwards AR, Chalam KV, Bressler NM, Glassman AR, Jaffe GJ, Melia M, Saggau DD, Plous OZ. Reproducibility of spectral-domain optical coherence tomography retinal thickness measurements and conversion to equivalent time-domain metrics in diabetic macular edema. JAMA Ophthalmol. 2014;132:1113-1122.
- Sun JK, Jampol LM. The Diabetic Retinopathy Clinical Research Network (DRCR.net) and its contributions to the treatment of diabetic retinopathy. Ophthalmic Res. 2019;62:225-230.
- Spaide RF. Retinal vascular cystoid macular edema: review and new theory. Retina. 2016;36:1823-1842.
- Campochiaro PA, Bhisitkul RB, Shapiro H, Rubio RG. Vascular endothelial growth factor promotes progressive retinal nonperfusion in patients with retinal vein occlusion. Ophthalmology. 2013;120:795-802.
- Sabet-Peyman EJ, Heussen FM, Thorne JE, Casparis H, Patel SJ, Do DV. Progression of macular ischemia following intravitreal bevacizumab. Ophthalmic Surg Lasers Imaging. 2009;40:316-318.